<n_{eff}>

Basis

Spearman

SparCC



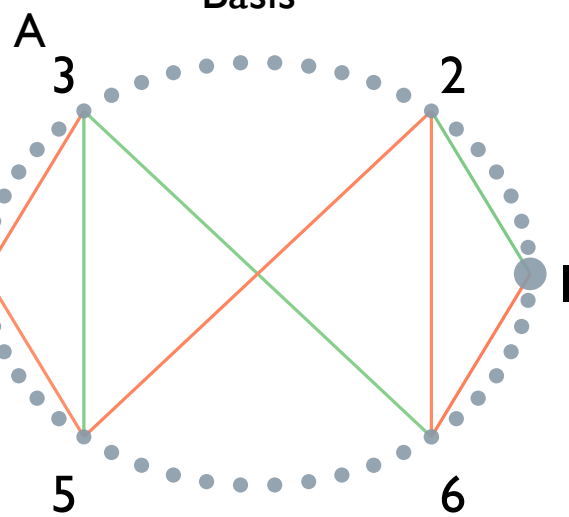

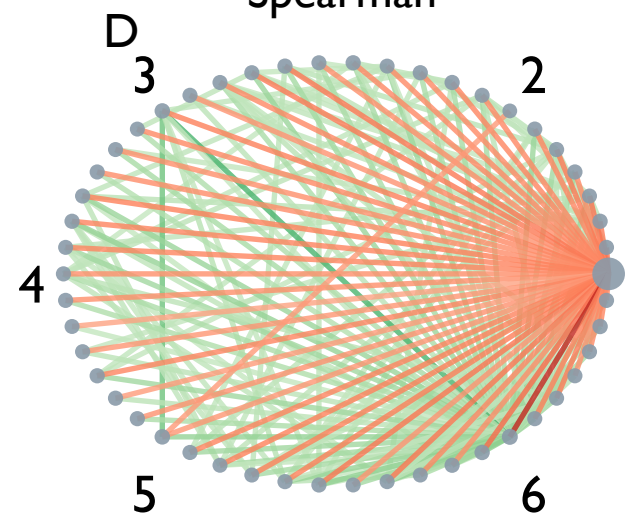

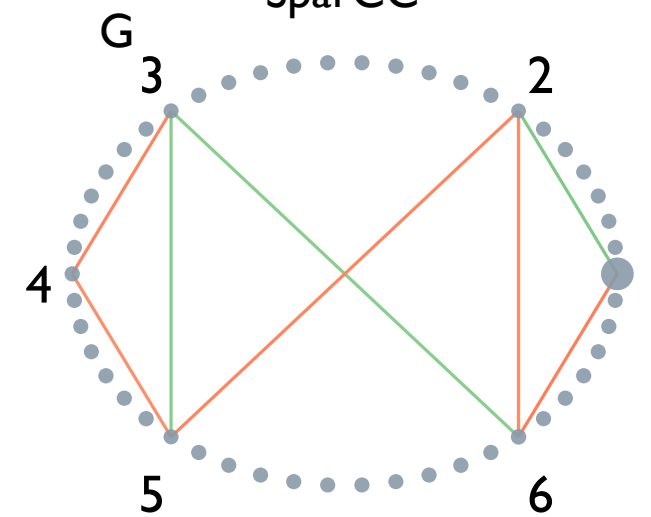

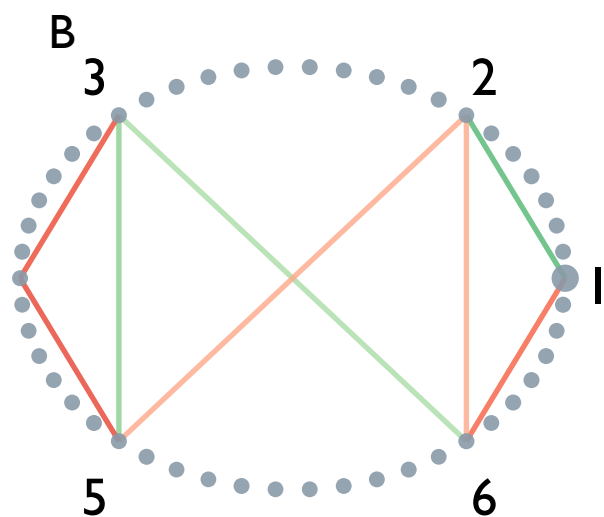

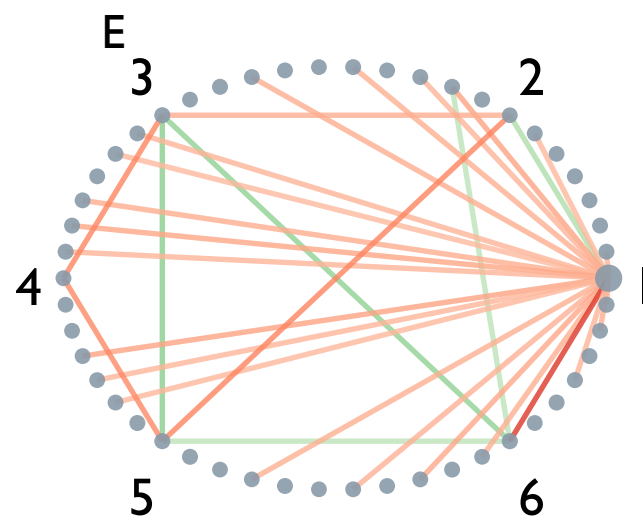

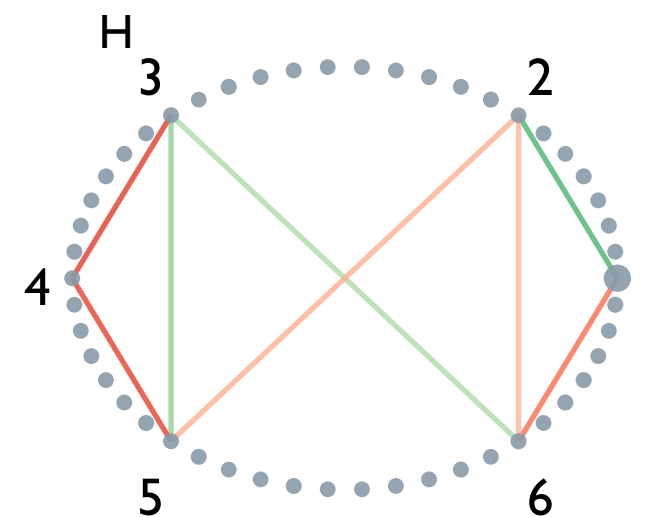

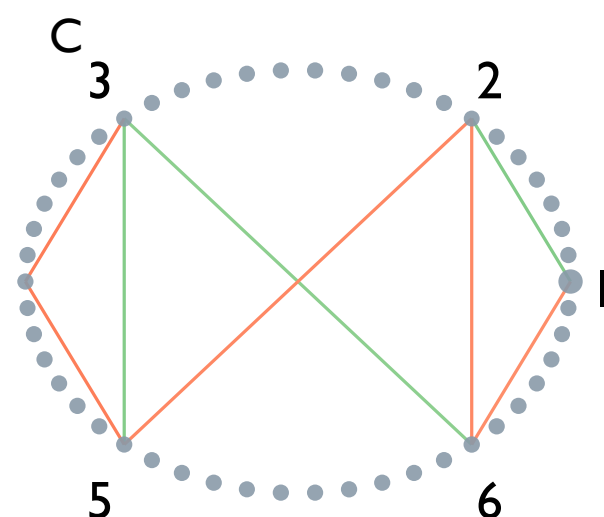

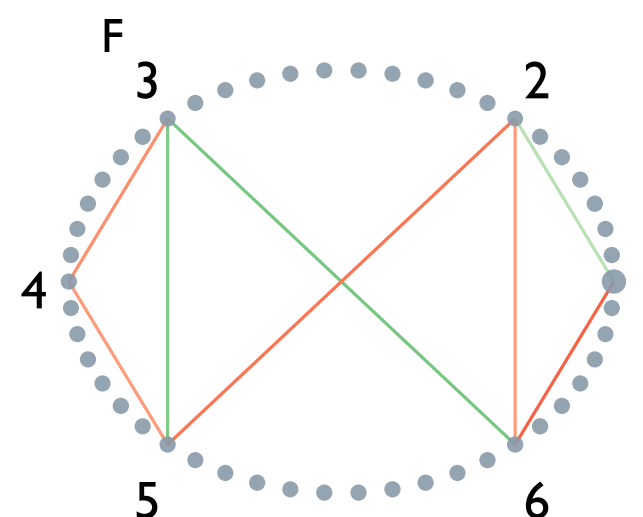

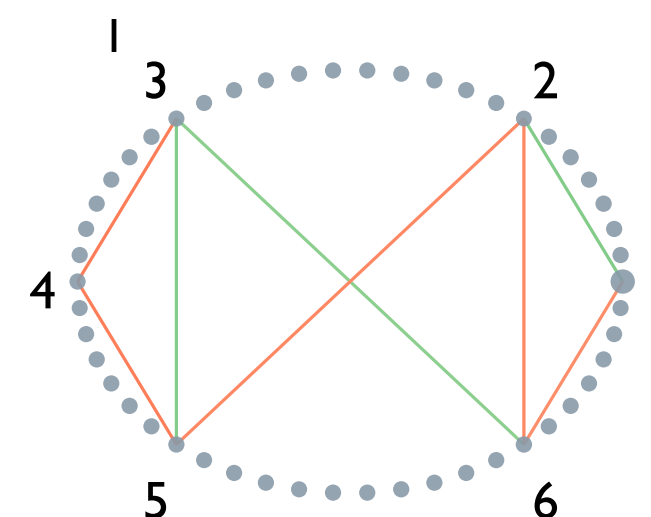

Posterior fornix

Mid vagina

Vaginal introitus

L_Retroauricular crease

R_Retroauricular crease

Anterior nares

Keratinized gingiva

Buccal mucosa

R_Antecubital fossa

L_Antecubital fossa

Hard palate

Stool

Tongue dorsum

Throat

Palatine Tonsils

Supragingival plaque

Subgingival plaque

Saliva